

Patient Education Gallery

Basal Cell Carcinoma



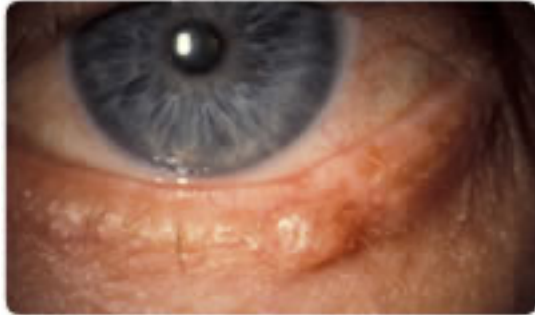

Basal Cell Carcinoma



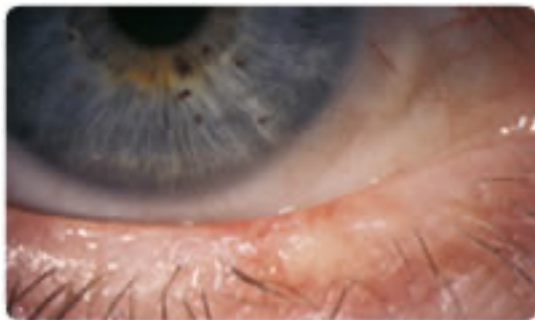

Infiltrative Basal Cell Carcinoma



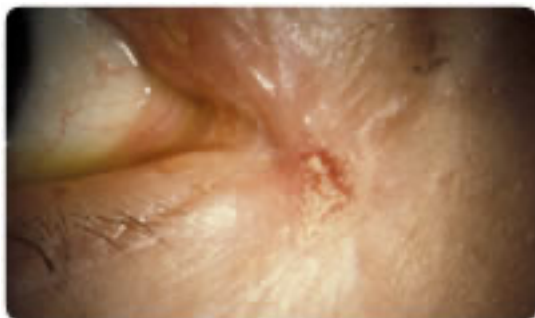

Medial Canthal Basal Cell Carcinoma



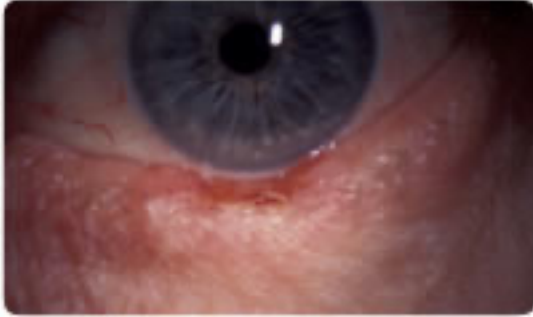

Ulcerative Basal Cell Carcinoma

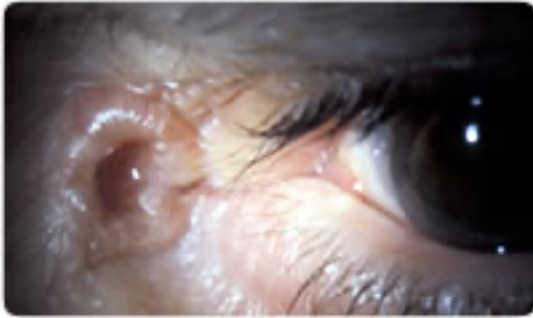

Umbilicated Basal Cell Carcinoma

Squamous Cell Carcinoma



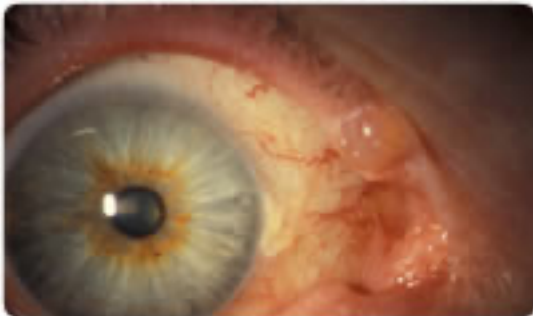

Cystic Squamous Cell Carcinoma



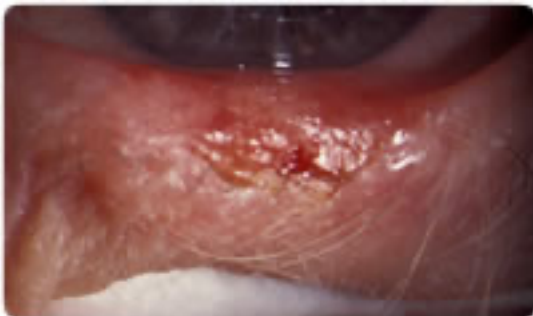

Squamous Cell Carcinoma

Eyelid Melanoma

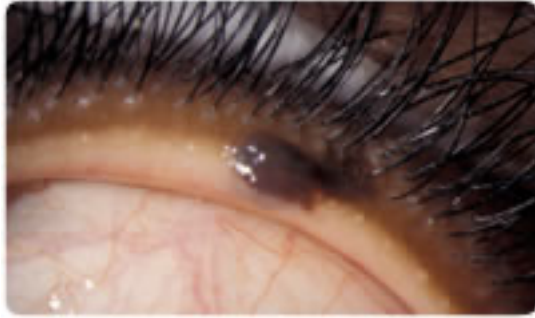

Melanoma

Sebaceous Cell Carcinoma

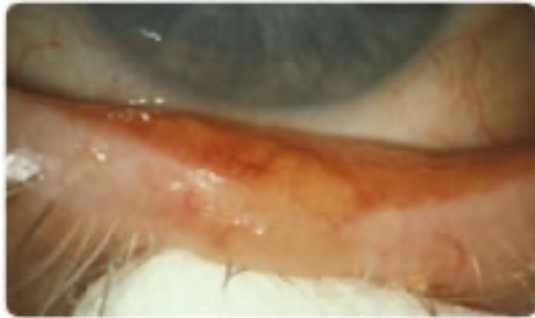

Sebaceous Cell Carcinoma



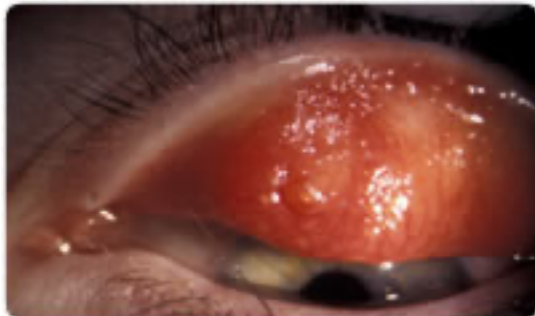

Sebaceous Cell Carcinoma

Unusual Lesions



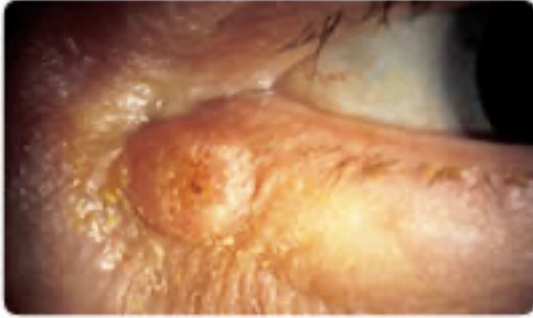

Keratoacanthoma

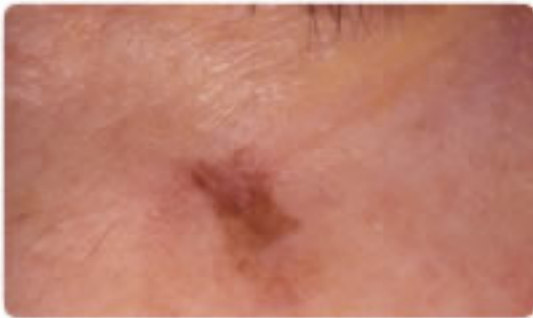

Lentigo Maligna

Non-Cancerous



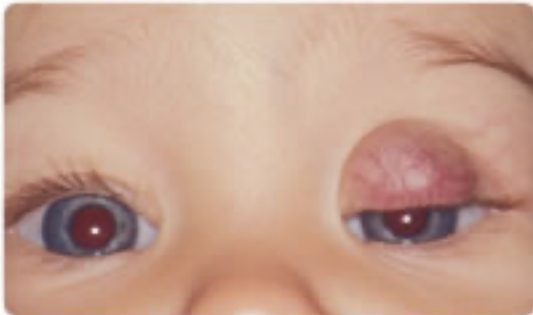

Capillary Hemangioma



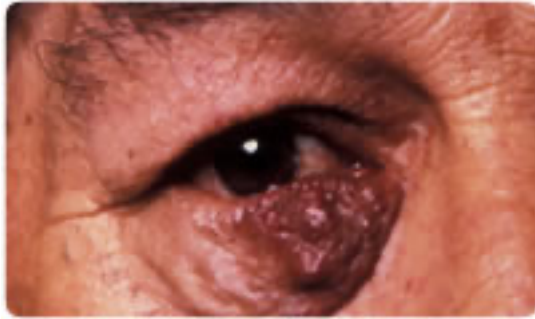

Cavernous Hemangioma



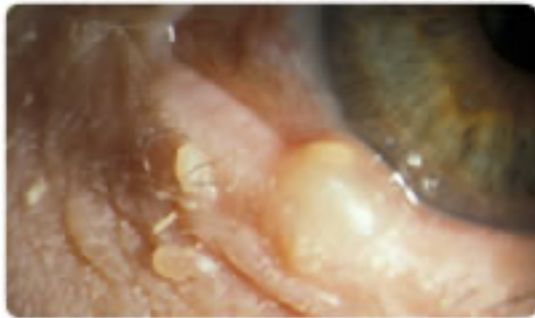

Eccrine Cyst



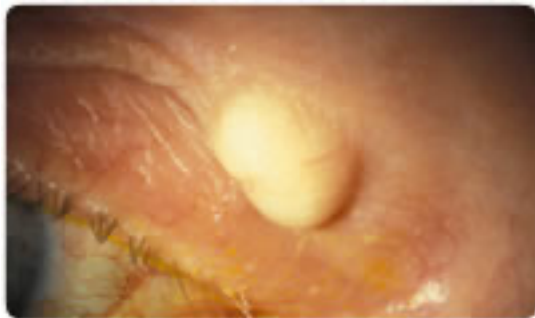

Epithelial Inclusion Cyst



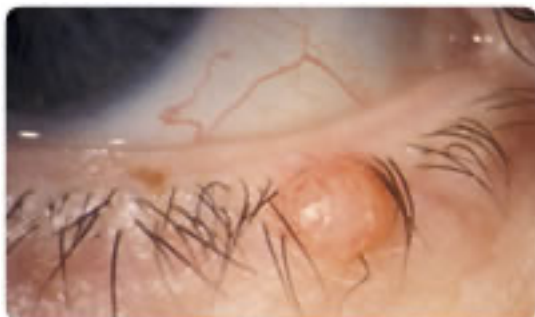

Trichofolliculoma



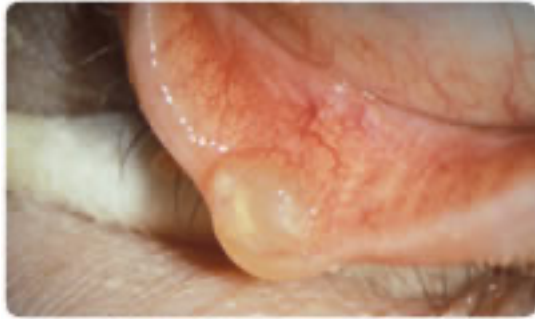

Apocrine Hidrocystomas



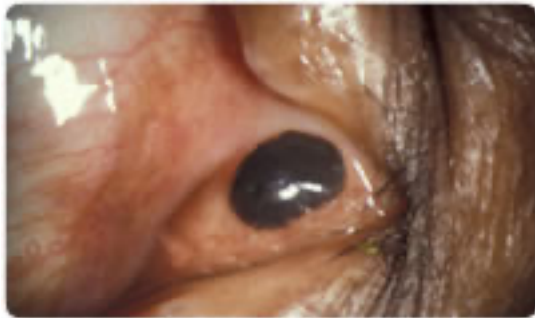

Compound Nevus



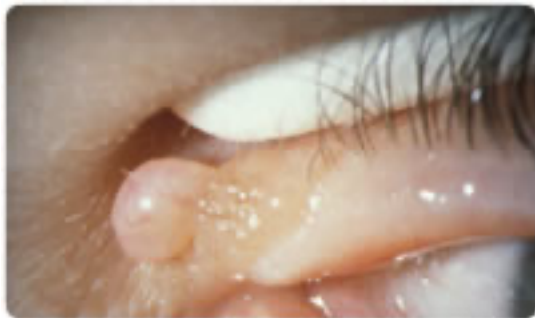

Intradermal Nevus



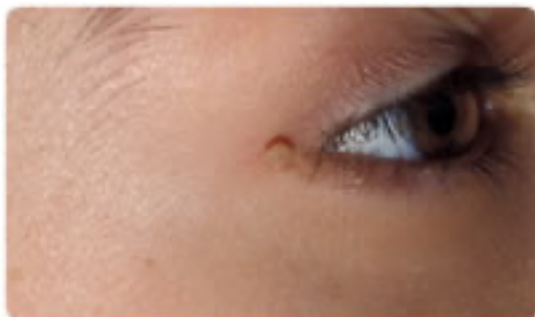

Verruca Vulgaris Papilloma



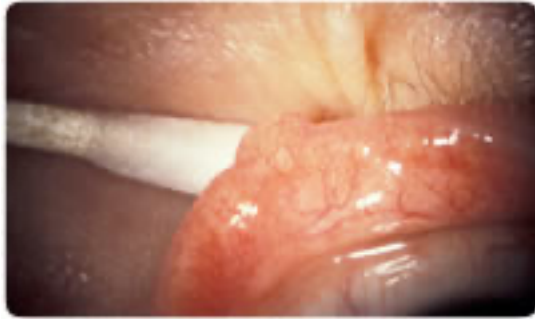

Papilloma



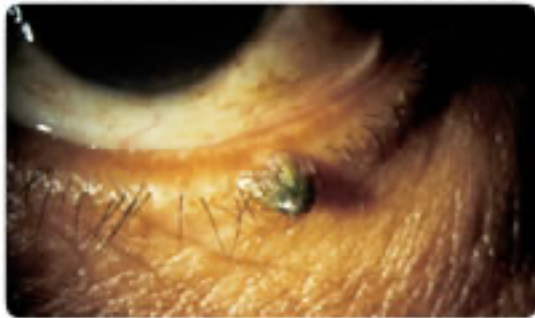

Seborrheic Keratosis
